



#11 internal root resorption

## coDiagnostiX™

## Patient data

Version 8.5

Name

Licensed to:

Date of birth: 19611018

Stan Okon, Stan Okon (10000... Patient ID: 10372



## Planning from Cone Beam Scan

## Screenshot

Universal numbering system (US)

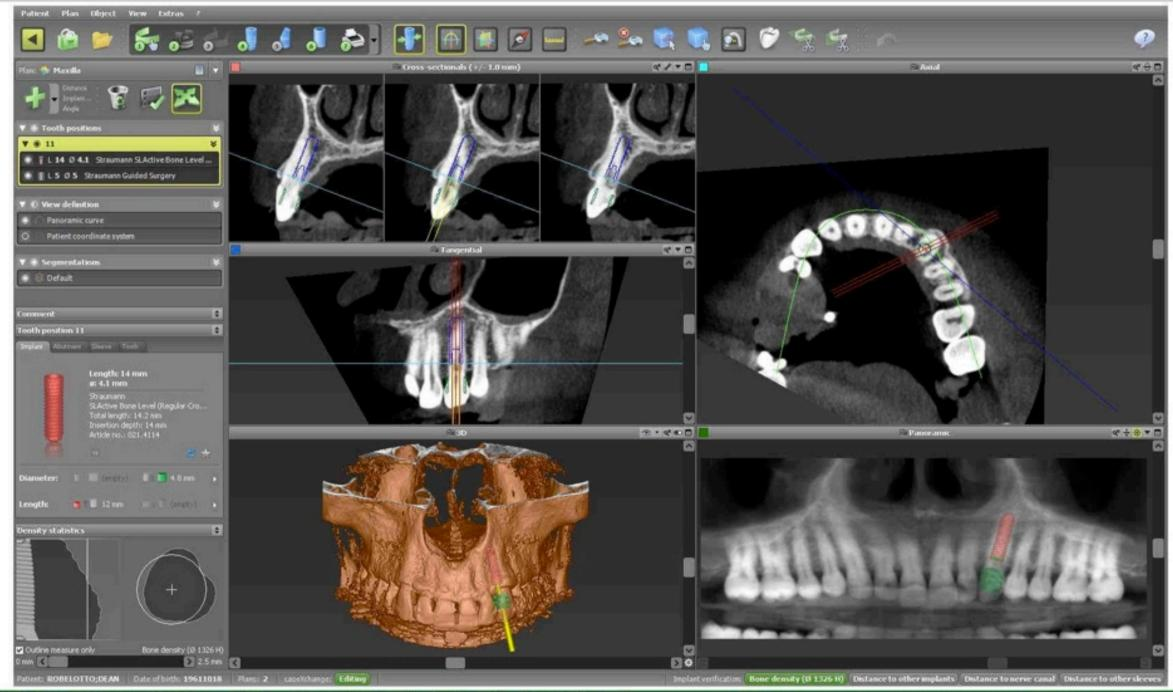

Disclaimer: This protocol is based on the data entered by the user of the odDiagnostiX<sup>™</sup> softwere in the coDiagnostiX<sup>™</sup> softwere is safely responsible for the correctness, completeness, and adequacy of all data entered. This protocol does not replace the evaluation and assessment of the individual case by an appropriately qualified dantal specialist. Institut Straumann AQ, its subsidiaries, or distribution partners disclaim any liability, express or implied, and beer no responsibility for any direct, indirect, punitive, or other damages in connection with or arising out of this protocol, with any errors in the professional Judgment, or with any errors or incompleteness in the data entered into the coDiagnostiX<sup>™</sup> software. They also disclaim any liability for damages in connection with or arising out of the usage of third party manufacturers' products.

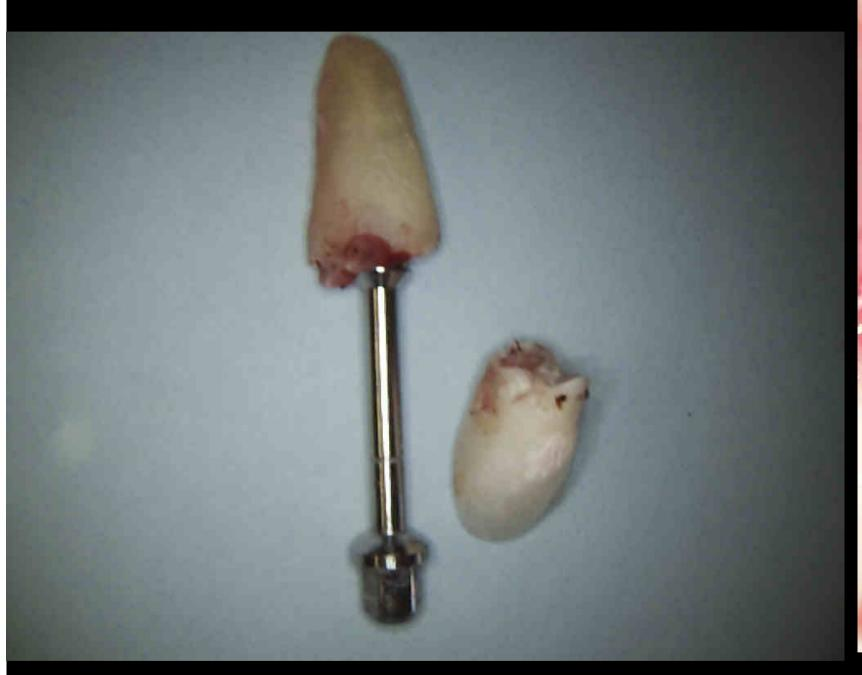

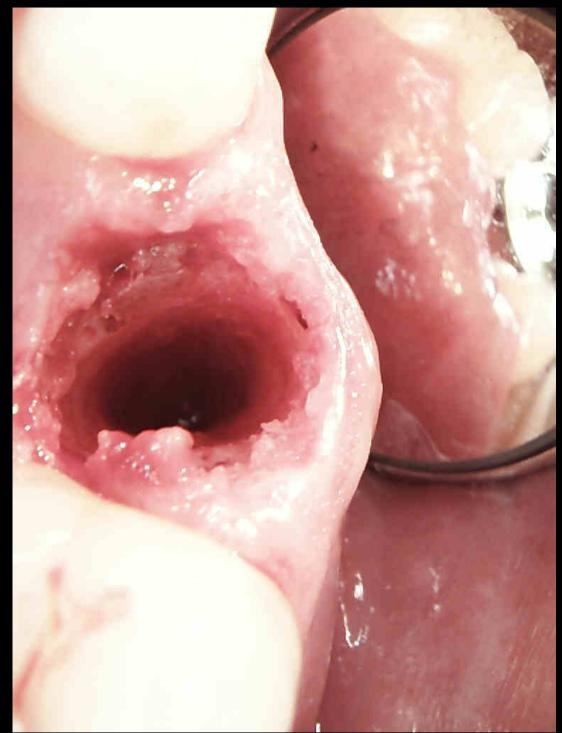

Flapless extraction with "X-tractor"



Drill guide from planning software

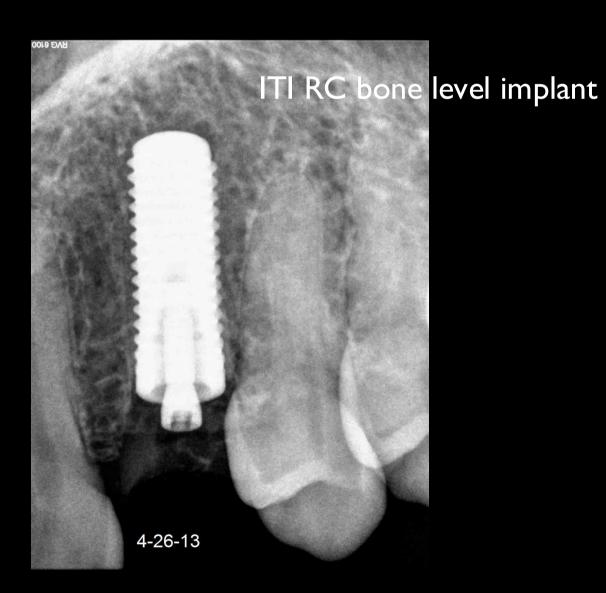

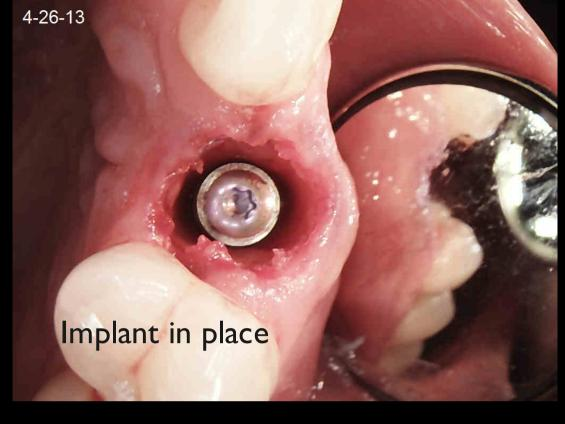

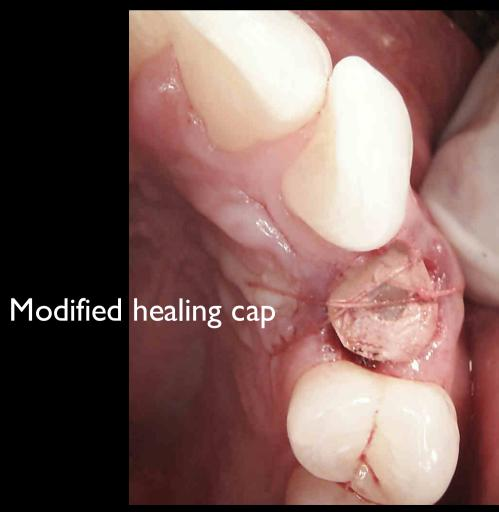

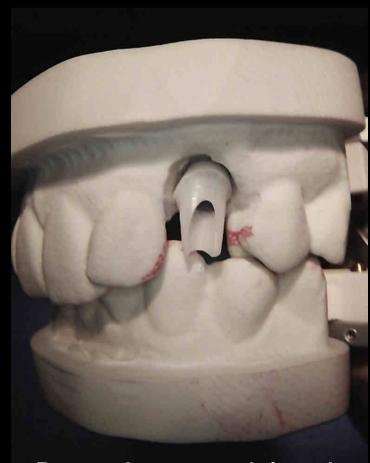

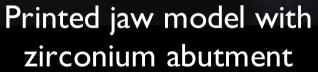

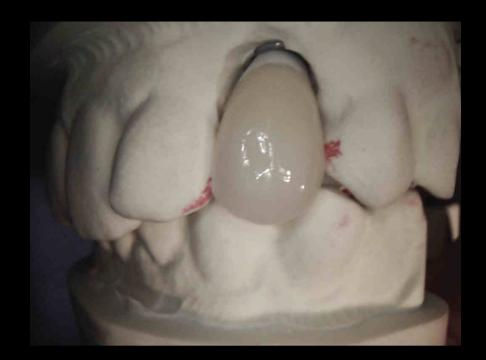

Position of implant optically scanned and transmitted to lab who fabricates zirconium abutment and mills the temporary

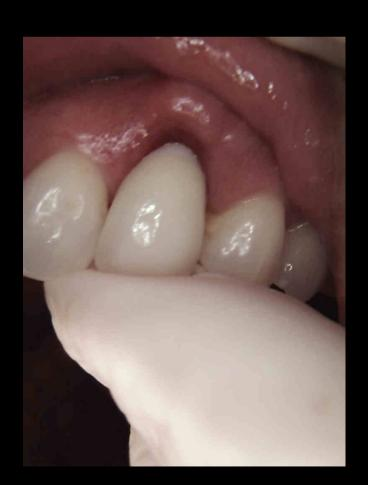

Machined temporary in place

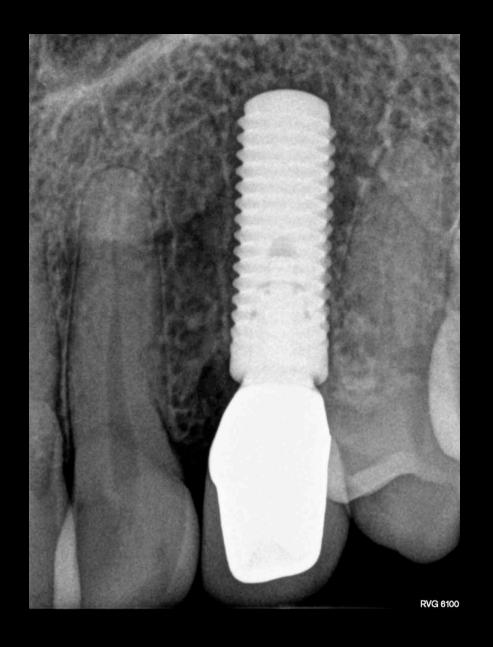

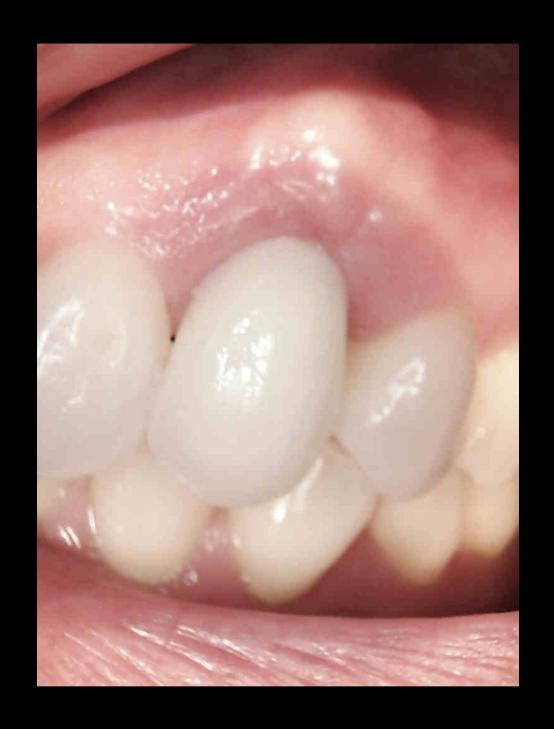

Final restoration on zirconium abutment

Restorative dentistry by Dr. Norman Huefner

